ISSN 2063-5346



# BREAST TUMOR DETECTION SYSTEM USING ADABOOST CLASSIFIER

Dr. C. Mariyal<sup>1</sup>, S. Indhumathi<sup>2</sup>, Dr. K. Paul Joshua<sup>3</sup>, R.Subhasini<sup>4</sup>

Article History: Received: 01.02.2023	Revised: 07.03.2023	Accepted: 10.04.2023
---------------------------------------	---------------------	----------------------

# Abstract

One of the main causes of death for women in developed countries is now recognized to be breast cancer. The best method for reducing mortality rates is early breast cancer identification. The capacity to detect breast cancer early, however, is necessary for faster therapy. In this method, feature acquisition is carried out during the pre-processing stage by applying Dyadic Transformation. The training data's column consistency patterns are then discovered using the useful technology of biclustering mining. The recurring patterns in tumors with the same label could serve as a possible diagnostic guide. Then, using a novel way for combining rules, the classification problem in various feature spaces is resolved by constructing component classifiers of the AdaBoost algorithm utilizing the diagnostic rules (PC-DFS).

Keywords—MRI Image, Image processing and segmentation, Feature extraction and Tumor detection.

<sup>1</sup>AssociateProfessor, PSNCET, Tirunelveli, India, mariyalwatson@gmail.com

<sup>2</sup>Assistant Professor, PSNCET, Tirunelveli, India, indhumathi1241997@gmail.com

<sup>3</sup>Professor, PSNCET, Tirunelveli, India, k.pauljoshua@gmail.com

<sup>4</sup>*IIM.E-Applied Electronics, PSNCET*, Tirunelveli, India, 230subha@gmail.com

DOI: 10.31838/ecb/2023.12.s1.112

# I. INTRODUCTION

In breast cancer cases, cancer can develop in the breast tissue. Symptoms of breast cancer include a lump, a change in the shape of the breast, swelling in the skin, discharge from the nipple, an inverted nipple, or a red or scaly area of skin. Affected individuals may experience bone pain, enlarged lymph nodes, shortness of breath, or yellowing of the skin. Female gender, adiposity, idleness, consumption of alcohol, HRT during menarche, ionizing radiation, early first reproductive age, late or no childbearing, advanced age, prior breast cancer diagnosis, and family history are risk factors for the development of breast cancer. In between 10 and 15% of cases, a person inherits the BRCA1 and BRCA2 genes from their parents. Cancers that appear in the tubes are known as ductal lymphomas, and cancers that appear in the lobules are known as lobular lymphomas. Preinvasive lesions, including ductal carcinomas, are precursors to many types of cancer. A biopsy of a suspicious mass is done to confirm a diagnosis of breast cancer. Several diagnostic tests are done to find the spread Ness of cancer outside the breast to select the effective treatment. Breast cancer type, severity condition, and aged woman affect outcome. Life expectancy in developed countries is more in UK and US population living to at least 5 years. Life expectancy is lesser in developing countries. It is more common in developed countries and is over 100 times more common in women.

The benefits and harms of screening are controversial. A Cochrane review (2013) concluded that it is not clear whether mammography screening is more beneficial or more dangerous.

The US Preventive Services Task Force found that screening for women aged 50 to 74 years was beneficial for women aged 40 to 70 years. The preventive strategy is the surgical removal of both breasts in selected high-risk women. Cancer patients may receive a variety of treatments such as surgery, radiation therapy, chemotherapy, hormone therapy, and targeted therapies. Breast conserving surgery and mastectomy are two different types of surgery. Breast reconstruction is possible during or after surgery. Treatment for people whose cancer has spread to other parts of the body is primarily aimed at improving comfort and quality of life. The type of breast cancer, the severity of the condition, and the age of the patient influences the outcome.

Men are much less likely than women to develop breast cancer.

- Breast cancer often begins in the milkproducing lobules or the lining of the milk ducts.
- A cancerous tumor may metastasize, or spread to other organs.
- Breast cancer is the most common invasive tumor in women. It is the root cause of 22.9% of all invasive cancers in women and 16.3% of all female malignancies. 18.2% of all cancer-related deaths worldwide, in both males and females, are caused by breast cancer
- With this proposed approach, we're attempting to foretell whether or not the sample observation is cancerous. A breast lump or an abnormal mammography is frequently the first indication of breast cancer. With a range of breast cancer treatments, stages range from early, curable breast cancer to metastatic breast cancer. Male breast cancer is a prevalent condition that requires significant consideration.

Interactive segmentation can generate effective segmentation results, but skilled experts still need to put in a lot of work before they get results, they are happy with. This thesis blends deep convolutional neural networks with graph cut regularisation to automatically obtain tumour segmentations.

The project's objective is to study automatic brain tumour segmentation. Although it doesn't require human input, this thesis uses an interactive brain segmentation system that has previously been successful. The tumour for the entire slice is automatically segmented. In this investigation, MRI image data was utilised. Magnetic resonance imaging (MRI) is a medical technique that uses magnetism, radio waves, and computers to create images of the architecture and physiological processes of the body in both healthy and unhealthy tissues. MRI provides a very accurate picture of the organs and may identify even the smallest structural changes in the human body. With a thorough MRI, doctors can examine various body parts and look for the existence of specific illnesses.

Digital image processing can be used on a computer to modify digital images. With an emphasis on visuals, it divides signals and systems. The creation of an image-processing computer system is DIP's principal goal. The system takes a digital image as input, processes it with effective algorithms, and outputs an image. Adobe Photoshop is used for illustration the most frequently. One of the most used programmes for editing digital images is this one. An image is used as the input data in imaging science, which is a branch of signal processing. Image processing involves turning a physical image into a digital one and applying various techniques to improve the image or eliminate important details.

For instance, the output or reaction of a photographic or video outline will be an image, an arrangement of characteristics, an arrangement of qualities, or parameters associated with the image. Standard signal processing algorithms are often applied to images in image processing frameworks, which treat them as two-dimensional signals.

The distinction between image processing and fields like image analysis and computer vision is up for discussion. On the continuum from image processing to computer vision, the processes at the low, mid, and high levels can be categorised. An essential component of image processing is the input image. After reviewing the fundamentals of image quality, performance measures for tumour and nontumor images are analysed to assess the image's quality.

## II. FIELD OF STUDY

D. O'Loughlin, M. J. O'Halloran (2018) [1] have applied the Clinical developments in microwave breast imaging and enduring difficulties. A thorough analysis of these recent clinical advancements is provided in this paper, comparing patient groups and trial results. First, a review of existing knowledge regarding the dielectric characteristics of human breast tissues is done using data from both studies measurement and operational microwave imaging equipment. Second, the pros and cons of operational microwave imaging system design aspects are examined for use in clinical settings.

A. H. Golnabi, P. M. Meaney (2019) [2] had

carried out 3-dmicrowave tomography adopting the smooth earlier regularisation technique. Evaluation in numerical breast phantoms created from anatomically accurate MRI scans. This study proved that the smooth earlier algorithm is reliable in three dimensions and can work well with a variety of intricate geometries and tissue property distributions. It reveals that when spatial information from MRI is included using soft prior normalization, microwave tomography is capable of reconstructing accurate tissue property distributions.

M. Omer, P. Mojabi, D. Kurrant (2018) [3] presented a demonstration of the concept for the use of anatomical data generated from ultrasound in microwave radar imaging. A technique for collecting the breast's information about the structure from ultrasound waves and combining radar-based image was established. In enhancing the image, these techniques work in concert to take advantage of the dielectric between glandular difference tissue at microwave frequencies and limited to a particular of ultrasound signals. The capability of this method to identify minute structural elements on the interior and exterior of the breast, which may offer context for the results' interpretation is one of its important features.

N. Abdollahi, D. J. Kurrant, P. Mojabi (2019) [4] have improved quantitative microwave imaging of the breast by including ultrasonic historical data. This novel approach is evaluated based on the algorithm's capacity to identify malignancies; imaging findings are quantitatively assessed. Four alternative versions of the previous knowledge are used to test performance, two of them are based on structural information and two are of based on permittivity values. The imaging ass algorithm's sensitivity to malignant tissue is observed to be increasing.

# III. EXISTING SYSTEM

Eigen non-iterative function-based algorithm is a multistage approach that is now in use for quantitative MWI of the breast and uses the quantitative previous information. The FEM-CSI algorithm uses this past knowledge as an inhomogeneous numerical foundation. In FEM-CSI, this effectively affects the contrast and the causes of the inverted contrast. The multistage method reduces the inversion process' instability and makes it simpler to precisely rebuild the inner details. Despite being equivalent to the previously mentioned MWI algorithms that use prior knowledge, the multistage technique has the special ability to capture scattered-field data using the same microwave data-acquisition device. The creation of a cheap single-modality breast imaging system is significantly aided by this.

#### **IV. PROPOSED SYSTEM**

To suggest the capture of both normal and abnormal breast microwave pictures. The image quality can be improved with preprocessing techniques, and it's helpful to split the breast area individually. Features are acquired using a user-participated feature scoring scheme. The training data's column consistency patterns are then identified using biclustering mining, a useful method. Adaboost method handles the issue of categorization in many feature spaces with an innovative combination strategy (PC-DFS).

#### A.Dyadic Transformation

The dyadic transformation, also known as the dyadic map, bit shift map,  $2x \mod 1$  map, Bernoulli map, doubling map, or sawtooth map,  $T:[0,1) \rightarrow [0,1)^{\infty}$ 

is a mapping technique.  $x \mapsto (x_0, x_1, x_2, ...)$ [1]  $x_0 = x$ 

$$\forall n \geq 0, x_{n+1} = (2x_n) \mod 1$$

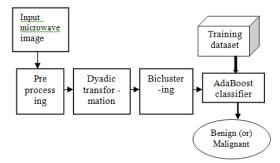

Fig.1.Proposed System Block Dig

$$T(x) = egin{cases} 2x & 0 \leq x < rac{1}{2} \ 2x - 1 & rac{1}{2} \leq x < 1 \ 2 \end{bmatrix}$$

The next iteration is achieved when the value of an iteration is written in binary notation. To

do this, the binary point is moved one bit to the right and, if the bit immediately to the left of the new binary point is a "one," it is

changed to a zero. This process gives origin to the name "bit shift map."

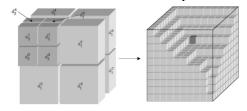

Fig.2.Dyadic transformation

An illustration of how chaos might develop from a straightforward 1-dimensional map is given by the dyadic transformation. This map

easily applies to other maps. The beta transition is one of significance, defined as  $T_{\beta}(x) = \beta x \mod 1$ 

[3]

#### B.Biclustering algorithm

A bi cluster is referred to as a pattern repeat is made up of instances and features in the rows and columns of matrix M, respectively. From the perspectives of physicians, a bichromate should exhibit some sort of diagnostic rule since it is a local coherent pattern. When determining the type of tumor mass, those tumor in a sample that contains with a comparable score under the same feature set seem to be more likely to make the same contribution. A pattern that regularly occurs indicates that it is one of the typical clinical symptoms of malignancies and can be used as a crucial diagnostic guideline. Each feature in a sample that contains in this situation should have the same or comparable values across a subset of features. The MSRS is defined as follows:

The following three steps make up the majority of the bi clustering algorithm:

Step 1 :In order to separate each column into multiple clusters, apply the hierarchical clustering algorithm with a distance threshold Theon in and refer to them as bicluster seeds (BS). Step 2: Using these bicluster seeds as a starting point,

a) To create an initial submatrix N, expand one column to all other columns for each BS.

b) Go through all of N's rows and columns.

c) Continue with the previous procedures till resultant predetermined values. Discard certain biclusters that are repetitive or redundant are completely engulfed by bigger ones.

After biclustering mining, the following step entails converting the discovered biclusters (i.e., diagnostic patterns) into diagnostic rules. A self-belief measure is suggested to identify the category and dependability of a rule when converting a bicluster into a descriptive rule. In our study, each descriptive rule is categorised as benign (B) or malignant (M) (M). There are two numbers given: the number of rows in a bicluster, Rbic, and the number of rows with the labels "benign" and "malignant," Rbenign and Rmalignant, respectively.

The confidence for the benign category (B) and that for the malignant category (M) can be calculated based on the instance labels (i.e., the final diagnostic result)

 $[confidence(B) = R_{benign} / R_{bic}]$  $confidence(M) = R_{bic} / R_{bic}$ 

[5]

As a result, the likelihood of a bicluster being benign or malignant is based on this confidence. The category of the larger confidence is then used to establish the category of a bicluster. If a bicluster's confidence C exceeds a specified threshold Tc, it is chosen as a diagnostic rule.

## C.Ada-boost classification

It can be coupled with other learning algorithms to enhance their performance. The outputs of the other learning algorithms, or "weak learners," are combined to generate a weighted total that represents the boosted classifier's final results. AdaBoost is adaptive in that it corrects weak learners who were misclassified by earlier classifiers for future scenarios. AdaBoost can be broken down by anomalies and noisy data. It may occasionally be less prone to the over fitting issue than other learning algorithms. Despite the fact that the final model might not converge to a powerful learner. AdaBoost (using decision trees as the weak learners) is frequently referred to as the best out-of-the-box classifier, even though every learning algorithm will tend to suit some problem types better than others and will typically have many different parameters and configurations to be adjusted before achieving optimal performance on a dataset. The AdaBoost algorithm's data on the relative "hardness" of each training sample is supplied into the procedure for creating the tree-growing algorithm when employed with decision tree learning.

$$H(x) = \sum_{[6]} \alpha_t h_t(x)$$

By minimising the loss function L, that is, by maximising, an Adaboost classifier of the aforementioned form can be trained. Each data sample xi is given a non-negative weight wi prior to training.

D. Training and Weighting

The classifier enhancement accepts an object x as input and produces a value denoting the item's class. It is a weak learner-based classifier.

For instance, in the two-class problem, the predicted object class is denoted by the sign of the weak learner output, and The degree of confidence in that classification is indicated by the absolute value.

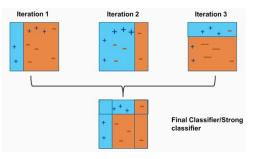

Fig.3.Trainig and Weighting

The adaboost algorithm significantly outperforms the boosting model. It is frequently utilised in machine learning. The algorithm's goal is to create a strong learning classifier by combining multiple weak learning classifiers.

#### V.RESULTS & DISCUSSION

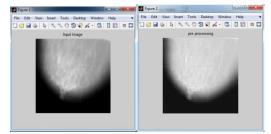

# Fig.4. Input image and Preprocessing image

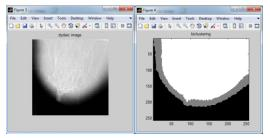

Fig.5.Dyadic transform image and Biclustering image

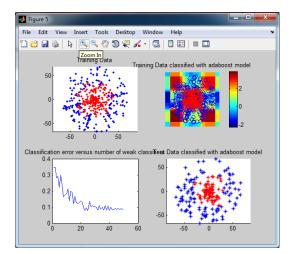

Fig.6. Ada boost classification

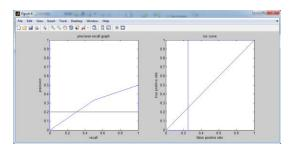

Fig.7. Performance analysis

#### VI. CONCLUSION

This study proposes a revolutionary system for **BI-RADS** lexicon-based characteristics classification of benign and aggressive breast cancers. An operator-based feature scoring technique is an innovative attempt to replace the procedures of noise removal, picture classification, and extraction of features in traditional CAD systems. Particularly when used with ultrasound data, each of these antiquated methods significantly affects the classification outcomes. Contrarily, we improve feature extraction by including clinical knowledge, which is widely embraced by medical professionals in real-world settings and strengthens the system.

#### REFERENCES

- [1] D. O'Loughlin, M. J. O'Halloran, B. M. Moloney, M. Glavin, E. Jones, and M. A. Elahi, "Microwave breast imaging: Clinical advances andremaining challenges," *IEEE Transactions on Biomedical Engineering*, 2018.
- [2] A. H. Golnabi, P. M. Meaney, S. D. Geimer, and K. D. Paulsen, "3dmicrowave tomography using the soft prior regularization technique:Evaluation in anatomically realistic mri-derived numerical breastphantoms," *IEEE Transactions on Biomedical Engineering*, vol. 66, pp. 2566–2575, Sep. 2019.
- [3] M. Omer, P. Mojabi, D. Kurrant, J. LoVetri, and E. C. Fear, "Proofof-concept of the incorporation of ultra sound-derived structuralinformation into microwave radar imaging," *IEEE Journal on Multiscaleand Multiphysics Computational Techniques*, no. In Press, 2018.
- [4] N. Abdollahi, D. J. Kurrant, P. Mojabi, M. Omer, E. Fear, and J. LoVetri, "Incorporation of ultrasonic prior information for improving quantitative microwave imaging of breast," *IEEE Journal on Multiscaleand Multiphysics Computational Techniques*, 2019.
- [5] J. LoVetri, E. Fear, I. Jeffrey, M. Omer, P. Mojabi, D. Kurrant, and N. Abdollahi, "A multimodal ultrasound-microwave quantitative imaging technique for breast cancer," (London, UK), in 12th

EuropeanConference on Antennas and Propagation (EuCAP), 2018.

- [6] E. C. Fear, J. Bourqui, C. Curtis, D. Mew, B. Docktor, and C. Romano, "Microwave breast imaging with a monostatic radarbased system: A study of application to patients," *IEEE transactions on microwavetheory and techniques*, vol. 61, no. 5, pp. 2119–2128, 2013.
- [7] L. M. Neira, B. D. Van Veen, and S. C. Hagness, "High-resolutionmicrowave breast imaging using a 3-d inverse scattering algorithmwith a variable-strength spatial prior constraint," *IEEE Transactionson Antennas and Propagation*, vol. 65, no. 11, pp. 6002–6014, 2017.
- [8] D. Kurrant, A. Baran, J. LoVetri, and E. Fear, "Integrating priorinformation into microwave tomography part 1: Impact of detailon image quality," *Medical physics*, vol. 44, no. 12, pp. 6461–6481,2017.
- [9] D. Kurrant, A. Baran, J. LoVetri, and E. Fear, "Integrating priorinformation into microwave tomography part 2: Impact of errors inprior information on microwave tomography image quality," *Medicalphysics*, vol. 44, no. 12, pp. 6482– 6503, 2017.
- [10] A. Zakaria, C. Gilmore, and J. LoVetri, "Finite-element contrast sourceinversion method for microwave imaging," *Inverse Problems*, vol. 26,no. 11, p. 115010, 2010.